Juvenile Xanthogranuloma

Pearls



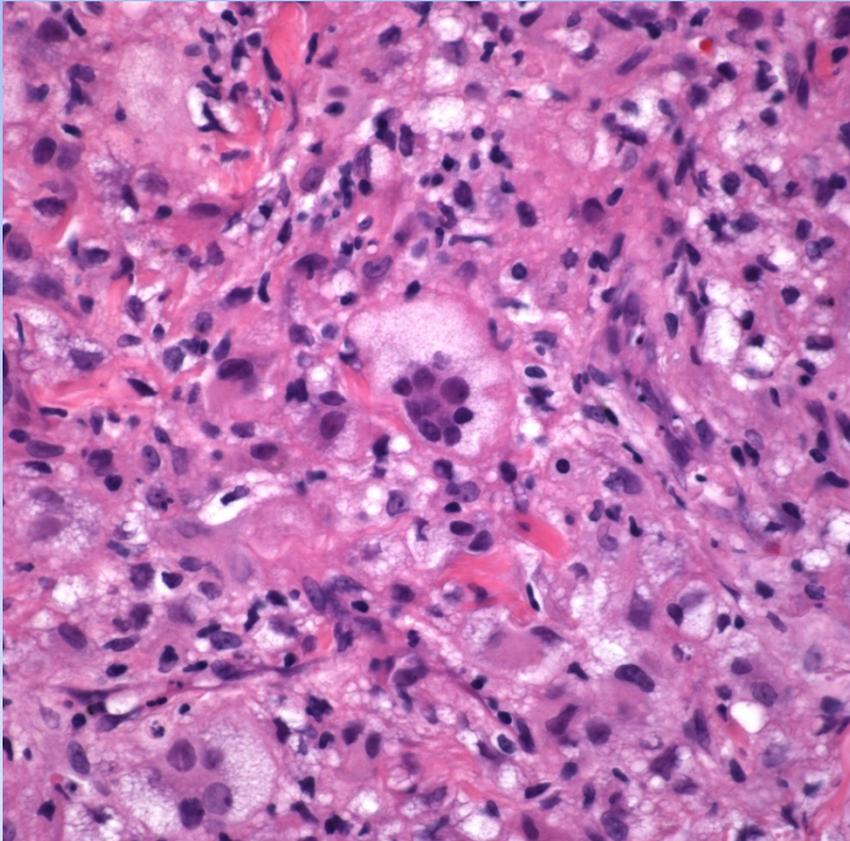

- Proliferation of foamy histiocytes, chronic inflammatory cells, and numerous Touton type giant cells
- Infiltrate separated from epidermis by Grenz zone
- Minimal cytologic atypia